# THE EFFECT OF PLATELET-RICH FIBRIN (PRF) VERSUS FREEZE-DRIED BONE ALLOGRAFT (FDBA) USED IN ALVEOLAR RIDGE PRESERVATION ON THE PERI-IMPLANT SOFT AND HARD TISSUES: A RANDOMIZED CLINICAL TRIAL

Anuruti Uniyal<sup>1</sup>, Rohit Rai<sup>2</sup>, Sambhav Jain<sup>3</sup>, Isha Jain<sup>4</sup>, Vipin Bhatnagar<sup>5</sup>

1. Reader, Department of Prosthodontics, Dental College Azamgarh

2. Reader, Department of Periodontics, Dental College Azamgarh

3. Reader, Department of Periodontics, Teerthankar Mahavir Dental College and Research Centre, Moradabad

4.MDS Endodontics, New Delhi.

5.Professor and Head, Department of Prosthodontics and Crown & Bridge, Dental College Azamgarh, Uttar Pradesh, India

# ABSTRACT

**Background:** The effectiveness of alveolar ridge preservation on bone regeneration and tissue healing has been thoroughly documented in the literature. This study aimed to evaluate the peri-implant soft and hard tissue changes after alveolar ridge preservation using either plateletrich fibrin (PRF) or freeze-dried bone allograft (FDBA) over a 12-month period following the prosthetic loading of implants.

**Methods:** In this randomized clinical trial, 40 individuals were recruited for alveolar ridge preservation using (1) FDBA or (2) PRF in mandibular molar region. At two follow-up sessions (six- and 12-months post-implant insertion), radiographic imaging and clinical examinations were done to assess marginal bone loss and soft tissue health, including gingival recession and bleeding on probing. The differences between study groups were analyzed using Generalized estimating Equations, the Binary logistic regression model, and Cochran's Q test.

**Results:** There was a statistically significant difference regarding gingival recession at both follow-up evaluations; values in the PRF group were considerably lower compared to the FDBA group (p < 0.05). The mean values for vertical marginal bone loss and bleeding on probing showed no significant differences between the two study groups (p > 0.05).

**Conclusions:** Except for gingival recession, applying PRF yielded comparable clinical results to FDBA after one year of implant loading and could be recommended as a potential biomaterial for alveolar ridge preservation following tooth extractions.

**Keywords:** Platelet-rich Fibrin, Freeze-dried Bone Allograft, Alveolar Ridge Preservation, Marginal Bone Loss

### **INTRODUCTION:**

The loss of residual alveolar ridge volume could inevitably occur following tooth extraction<sup>1</sup> by losing dimension horizontally and vertically due to the complicated bone turnover process <sup>2</sup>. The resorption of bony ridge volume necessary for effective implant therapy complicates tooth replacement, adversely affecting the treatment plan and the outcome of implantbased therapies <sup>3</sup>. As dental implant success principally depends on the interactions of the implant with the adjacent hard and soft tissues <sup>4,5,6</sup>, post-extraction sequels are required to be managed and maintained meticulously to obtain successful results and predictably re-establish function and aesthetics <sup>7</sup>.

The peri-implant marginal bone is the most susceptible zone to resorption after implant placement. Early crestal bone loss often occurs during the first 12 months after implant placement and progressively continues at a lower rate <sup>8</sup>. Several factors are believed to be implicated in crestal bone loss, such as peri-implant soft tissue health <sup>9</sup>, the reorganization of the periodontal biologic width, and the implant crest module<sup>8</sup>. Bone quality is another vital factor related to the rate of MBL around dental implants. A poor-quality grafted bone around implants, compared to a residual native one, can negatively affect the crestal bone due to the higher strain distribution at the crestal level. So ideally, the grafted bone should be just as or even more stiff than the adjacent native bone  $^{10}$ .

Several surgical techniques and different biomaterials are used to optimize the quantity and quality of the bone for implant-based treatments. One of these augmentation techniques is alveolar ridge preservation (ARP)<sup>11,12</sup>. In this method, the extraction socket is filled with biomaterials to compensate for the physiologic remodelling of the bone <sup>13</sup>. This procedure makes implant operation easier and might eliminate the need for additional bone augmentation in the future when implant placement is delayed for the patient due to site-related reasons <sup>1</sup>.

Two leading ends are involved in ARP; the first is to prevent ridge resorption from dimensional disrupting the ridge's integrity. The second objective is to create vital bony tissue at the location of the extracted root to aid in placing implants and achieving adequate osseointegration <sup>14</sup>. In ARP. numerous biomaterials and procedures are used to accomplish these two objectives, including autogenous bone, bone substitutes such as allografts, xenografts, synthetic compounds, autologous blood products, and bioactive materials <sup>1,15</sup>.

Freeze-dried bone allograft (FDBA) is a commonly used biomaterial in ARP. Due to their osteoconductive qualities, simple application <sup>16</sup>, ability to preserve the ridge's dimensional stability, lack of need for a second surgery or donor sites, low cost, broad accessibility, and lower resorption rates than some other materials, FDBAs are becoming increasingly popular<sup>1</sup>. However, their usage has several drawbacks, such as infection transfer risk <sup>17,18</sup>. Although rare, an increased chance of infection in sites with low vascularity has been reported, attributed to its slow revascularization by 19 the creeping substitution process

Allograft material's increased shelf life and reduced immunogenicity can be achieved through freeze-drying but at the expense of osteo-inductive potential, structural strength, and osseointegration <sup>20</sup>.

Second-generation platelet substrate platelet-rich fibrin (PRF) is a dense scaffold of a fibrinous matrix polymerized in a fourmolecule structure. It is non-toxic and nonimmunogenic and is abundant in autogenous growth factors like TGF- $\beta$ 1, PDGF-AB, VEGF, platelet and leukocyte mediators like IL-1 $\beta$ , IL-4, and IL-6<sup>21</sup>, cytokines, and circulating stem cells <sup>22</sup>. PRF has been considered another promising material in filling bony defects, benefiting from stimulating osteoblastic differentiation and proliferation, which reinforces adjacent bone and accelerates bone regeneration by gradually releasing autologous growth factors <sup>23,24,25,26</sup>. It could enhance the early stages bone of regeneration by delivering high a concentration of growth factors more than their physiological level to the surgical site without the risk of infection transfer as allografts <sup>27,28</sup>. PRF membranes can inhibit osteoclastogenesis from hematopoietic progenitors in bone marrow cultures and have favourable results in ARP<sup>29</sup>.

Many studies indicated PRF superiority for alveolar ridge preservation regarding the bone fill percentage and marginal bone level stability <sup>28,30</sup>. Several clinical studies have also confirmed the short-term benefits of PRF application in ARP after tooth extraction <sup>11,31,32</sup>. Still, limited reports investigate its efficacy after implant loading compared to other graft biomaterials and scaffolds. Considering the optimal effectiveness and potential value of FDBA and PRF in bone regeneration <sup>33,34</sup>, this study aimed to assess bone loss and soft tissue changes around implants following alveolar ridge preservation with these two biomaterials during the first year of loading. The null hypothesis was that the two groups would have no significant differences in marginal bone loss and soft tissue indices.

### MATERIAL AND METHODS:

### Patient selection

The research included 40 subjects who needed single tooth molar extractions in the mandibular arch and subsequent implant therapy. Patients who were required to extract a hopeless mandibular molar and receive a dental implant afterward, were considered for enrolling in the study. The causes of tooth extraction included inadequate crown-to-root ratio, extensive non-restorable caries, failed root canal treatment, and fractured roots. The following inclusion criteria were utilized for screening the subjects: Age 18 years old or more, adequate systemic health status (ASA I and II), plaque index < 25%, and sufficient mesiodistal and interocclusal space. Patients with a history of systemic diseases, radiotherapy to head and neck, chemotherapy, conditions/medications that affect bone metabolism, smokers, patients with untreated periodontal diseases, teeth having periapical or periodontal lesions, teeth with buccal bone defects (dehiscence or fenestration), patients with thin gingival biotype, and keratinized gingiva < 4 mm around the teeth were excluded.

All patients recruited to be included in this study were first informed about the trial's details and signed informed consent before enrolment. Patients could leave the research at any moment, and were ensured their information was confidential.

The sample size was calculated using GPower to be at least 15 participants in each group considering type one error of 0.05, power of 0.8, and effect size equal to 1.095 based on a previous study <sup>32</sup>. Therefore, considering the 20% dropout, the final sample size was 18 participants in each group.

Patients who met the requirements were randomly divided into a pair of groups with a 1:1 allocation ratio: Group 1 (n=20): Alveolar ridge preservation using FDBA; Group 2 (n=20): Alveolar ridge preservation using PRF.

### Surgical procedures

Patients were anesthetized using an anesthetic solution containing lignocaine HCl 2% + epinephrine 1:100,000 (Lignox<sup>®</sup>, Indoco, Warren). The teeth were extracted as atraumatically as possible. Following the atraumatic teeth extraction, the buccal and lingual bone plates were assessed under magnification (magnification loupe  $\times 3.5$ ) for bone defects to exclude sockets with bone dehiscence, fenestration. or fracture.

Random allocation software was used to produce a random sequence, and a randomized allocation table was generated through balanced block randomization. The research statistics partner created the randomized allocation list. and the practitioner distributed sequentially numbered sealed envelopes labelled "A" or "B" to patients before applying ARP with either FDBA (envelope A) or PRF (envelope B). Control and test sites were chosen randomly using the randomization list. The surgeon became aware of the group (control or test) immediately when performing the procedure; hence, blinding was not possible due to the detectability of surgery outcomes by both the patient and surgeon.

In the first group, the extraction sockets were filled using FDBA (150–1000  $\mu$ m, SureOss Allograft Bone Material) without elevating the flap. A resorbable collagen sponge (ColoPlug, ColoGenesis) was used to cover the socket <sup>35,36</sup>.

For the second group, 10 ml of the patient's venous blood was obtained from the antecubital area. The sample was centrifuged in an IntraSpin machine (Intra-Lock International Inc., Boca Raton, FL, USA) for 12 min at 2700 rpm to obtain PRF, based on a procedure described by Dohan et al. <sup>21</sup>. One to three PRF clots were placed inside the extraction socket and enclosed with a PRF membrane.

A 4-0 monofilament nylon suture (Ethicon Sutapak) was applied to all sockets with a figure-of-eight design for securing the collagen sponge or the PRF membrane over the socket during the early healing phase. Each patient was surgically managed in one single session. Postoperation instructions were given verbally and in written form to all patients. Analgesics (ibuprofen, 400 mg, for five days, three times per day), antibiotics (amoxicillin, 500 mg, three times a day for five days), and mouthwash (chlorhexidine, 0.2%, twice daily for one week) were prescribed for all patients. The sutures were removed 14 days after the surgery.

Four months later, all patients received dental implants at the preserved sites. Following a full-thickness flap elevation, implant sites were prepared according to the protocol (25 Ncm, 800 rpm) proposed by the implant manufacturer (Dentium, South Korea). The implants used in this study were Dentium Superline bone-level implants (Dentium, South Korea) with a double threaded root-form tapered body design coated with an S.L.A(Sandblasted with Large grits and Acid etched) surface treatment. The size of the implants was determined according to the existing bone dimensions (width and length) evaluated by preoperative examinations radiographically by cone-beam computed tomography (CBCT) images <sup>37</sup> and clinically by determining the available interdental space. Α notable attempt was made to maintain > 1 mm of buccal bone during the insertion of the implants. Additionally, the implants were positioned about 3 mm below the apical margin of the eventual restoration and at least 1.5 mm away from the neighbouring teeth. Implants were tightened with a torque wrench until fixtures had primary stability of at least 25 N centimeters (Ncm). All subjects needed no more augmentation procedures for implant insertion. All implants were left in place for three months to achieve proper osseointegration.

In the third stage of surgery, a crestal incision was made on the sites of placed implants in such a way as to maintain at least 2 millimeters of keratinized gingiva at the implants' buccal surface. Following the elevation of a full-thickness flap, a gingival former (Dentium Superline, South Korea) that matched the attachment size was positioned.

All surgical procedures were performed using similar and standardized protocols to remove the effect of operative variables.

# Prosthetic protocol

Soft tissue healing around the gingival former was allowed for four weeks, and then a fixture-level impression was made using a closed-tray technique with additional silicone material (Honigum, DMG, USA) as per its manufacturer's instructions.

Straight abutments (Engaging Hex Milling Abutment, Dentium Superline, South Korea) with a gingival height of 0.5 mm were selected for all restorations. In case of different gingival heights surrounding an implant, the highest level was selected, and the other abutment surfaces were prepared using a tapered diamond bur with a final finish line subgingivally positioned 0.5 mm. After preparing the abutments, Pattern Resin (GC Corporation, USA) was used to wax up a metal framework for a cementretained metal-ceramic crown. A cobaltchromium alloy (Wirobond® C, Bego, Germany) was used to cast the framework. Throughout the second session, the abutments and metallic frameworks were clinically evaluated. In the third session, intraoral adjustments of the fused porcelain (VITA VM ceramic, VITA Zahnfabrik, Germany) involving facial/lingual contours, interproximal contacts, occlusion, and esthetic appearance of the restoration were clinically performed. Afterward, the restorations were glazed per the manufacturer's recommendations (VITA Akzent Plus Glaze LT; Vita Zahnfabrik, Germany).

In the final prosthetic session, abutments were tightened to a torque of 25 Ncm using a new screw (Dentium Superline, South Korea). A Teflon band was used to seal access holes, and temporary cement (Dentotemp, Itena, France) was utilized to cement the glazed restorations. The extra cement was then removed completely. The thorough elimination of excess cement and seating of the prostheses were radiographically checked (baseline radiograph) while blinding the clinician to the type of biomaterial employed in the alveolar ridge preservation stage.

#### Radiographic and clinical evaluations

The peri-implant marginal bone loss (MBL) was evaluated  $t_1 = 0$ ,  $t_2 = 6$ , and after delivering  $t_3 = 12$  months the prostheses using a standardized periapical digital radiograph (Soredex Digora Optime, Finland) with a size-2 sensor and a film holder (Kerr, Kerr dental, Switzerland). All the follow-up and baseline radiographic images were standardized using the same RVG holder in parallel <sup>38,39</sup>. An occlusal bite index made of high-viscosity additional silicone putty material (Honigum, DMG, USA) was utilized for bite registration to guarantee that the film was placed correctly while taking followup radiographs, providing reproducible periapical radiographs <sup>26,32</sup>. The same exposure settings were also applied in all the sessions for individual patients. According to Fig. 1, the distance between the abutment-restoration interface (crown margin) and the crestal bone-fixture interface was measured in Vatech RVG software (Vatech, South Korea) at the distal and mesial surfaces of the implant and time points  $t_1$ ,  $t_2$ , and  $t_3$ . The diameter and length of the implants, which were already known, were utilized to calibrate the measurements in radiographs. The same clinician measured this distance three times for individual patients, and its mean level was reported to lower the error.

**Fig. 1:** Radiographic assessments. (**a**) At the time of restoration delivery (baseline); (**b**) At six months follow-up; (**c**) At 12 months follow-up

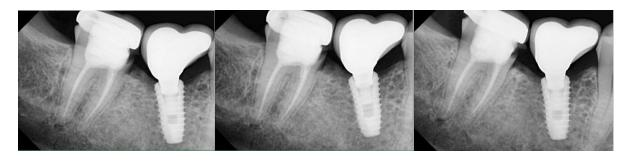

(a)

**(b)** 

A 0.2–0.25 N calibrated periodontal probe (Click-Probe, Kerr Corp, Orange, CA, USA) was employed to evaluate the soft tissue health by measuring bleeding on probing (BoP) at the distobuccal and mesiobuccal points and time points  $t_1$ , (c

 $t_{2}$ , and  $t_{3}$ . The gingival recession (GR), defined as the difference in the mid-buccal distance from the free gingival margin to the restoration margin compared to the distance at baseline, was also measured as another periodontal indicator. An evaluator (H.Z.) blinded to the follow-up grouping performed the clinical and radiographic

examinations. The steps involved in structuring this experiment are presented in

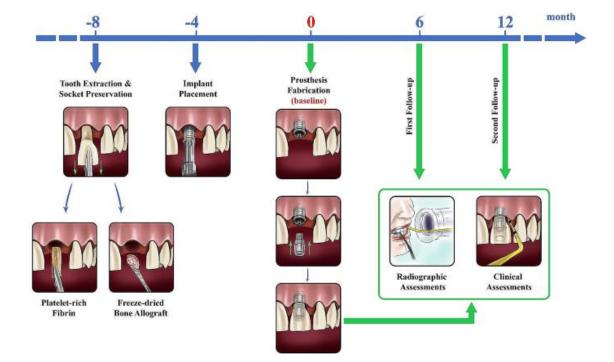

Fig. 2. Time frame and intervention steps involved in structuring this experiment

#### Statistical analysis

The Statistical Package for the Social Sciences (SPSS, Version 22.0) was used to analyze the data. The Generalized Estimating Equations (GEE) model with the Least Significant Difference (LSD) test as the pairwise comparison method was applied compare the treatments to regarding MBL during the study follow-up. Furthermore, the Binary logistic regression model and Cochran's Q test were used to compare the risk of GR and BoP between the study groups and to test trends within the study groups. The level of significance was set at 0.05. The statistical studies were performed by a statistician blinded to the

chosen treatment method, resulting in objective data analysis.

# **RESULTS:**

This randomized clinical trial recruited 40 patients who needed tooth removal and potential implant treatment from September 2021 to June 2023. After reaching the anticipated sample number, the recruitment process ended. The patients were 37.5% (n = 15) males and 62.5% (n = 25) females. The average age of patients was 37.25 (22–50) and 30.81 (21–50) years in Groups 1 and 2, respectively. The characteristics of the cases in each study group are depicted in Table 1.

# Table 1 Baseline characteristics of the study

Characteristics	Group 1	Group 2
	(FDBA)	(PRF)
Number of implants	20	20
Mean age (years)	37.25	30.81
	(22–50)	(21–50)
Male/Female	5/15	10/10
Tooth extracted and replaced:	11/9	13/7
First molar/ Second molar		
Reason for tooth extraction:	4/10/3/3	2/11/4/3
Inadequate crown-to-root ratio/extensive non-restorable		
caries/failed root canal treatment/ fractured roots		
Implant Length (mm):	2/8/8/2	1/9/7/3
8/10/12/14		
Implant Diameter (mm):	6/10/4	10/7/3
3.6/4.0/4.5		

Due to inadequate cooperation in returning for the follow-up exams, two patients were excluded from the prosthetic stage (Fig. 3). Thirty eight patients—23 females and 15 males—were ultimately evaluated for hard and soft tissue changes.

# Fig. 3

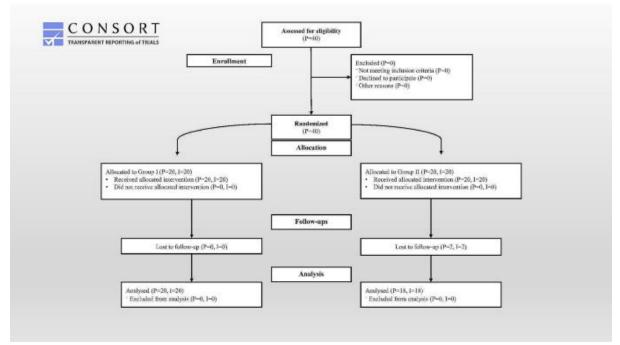

CONSORT flow chart of the included, excluded, and studied patients. (P = Number of Patients, I = Number of Dental Implants

# Marginal bone loss around implants

The mean MBL around implants in the FDBA group were  $0.19 \pm 0.19$  (mesial) and  $0.29 \pm 0.32$  (distal) after six months and  $0.36 \pm 0.23$  (mesial) and  $0.40 \pm 0.34$  (distal) after 12 months. These measures were  $0.15 \pm 0.12$  (mesial) and  $0.07 \pm 0.06$  (distal) after six months,  $0.26 \pm 0.19$  (mesial), and  $0.20 \pm 0.15$  (distal) after 12 months in the PRF group.

The GEE model showed a significant interaction between group and time variables for all research outcomes. According to the between-group analysis, there was no significant difference in MBL between the study groups at either of the follow-up intervals (Table 2). The most considerable mean difference between the groups was seen at the second follow-up for the mesial MBL [MD = 0.448, 95% CI= (-0.284, 1.180)] (Fig. 4a). Furthermore, increasing trends were seen in both groups for both MBL responses (Fig. 4). Based on the within-group analysis, all pairwise comparisons were statistically significant (Table 3).

MBL	Time	Group 1	Group 2	MD (95% CI)	<i>P</i> -value
Response		(FDBA)	(PRF)		
Mesial	Time 1	$2.2 \pm 1.22$	$2.04 \pm 1.12$	0.1607 (-0.5636	6, 0.664
				0.8850)	
	Time 2	$2.4 \pm 1.35$	$2.11 \pm 1.1$	0.2867 (-0.4724	, 0.459
				1.0458)	
	Time 3	$2.67 \pm 1.3$	$2.22 \pm 1.06$	0.4485 (-0.2839	, 0.230
				1.1809)	
Distal	Time 1	$2.23 \pm 1.07$	$2.29 \pm 1.36$	-0.0597 (-0.8219	, 0.878
				0.7025)	
	Time 2	$2.52 \pm 1.08$	$2.37 \pm 1.38$	0.1554 (-0.6188	, 0.694
				0.9297)	
	Time 3	$2.73 \pm 1.06$	$2.5 \pm 1.41$	0.2301 (-0.5461	, 0.561
				1.0063)	

Table 2 Between-group comparison of MBL responses at each follow-up time

Values were presented as mean ± standard deviation, MD: Mean difference (Group 1 – Group 2)

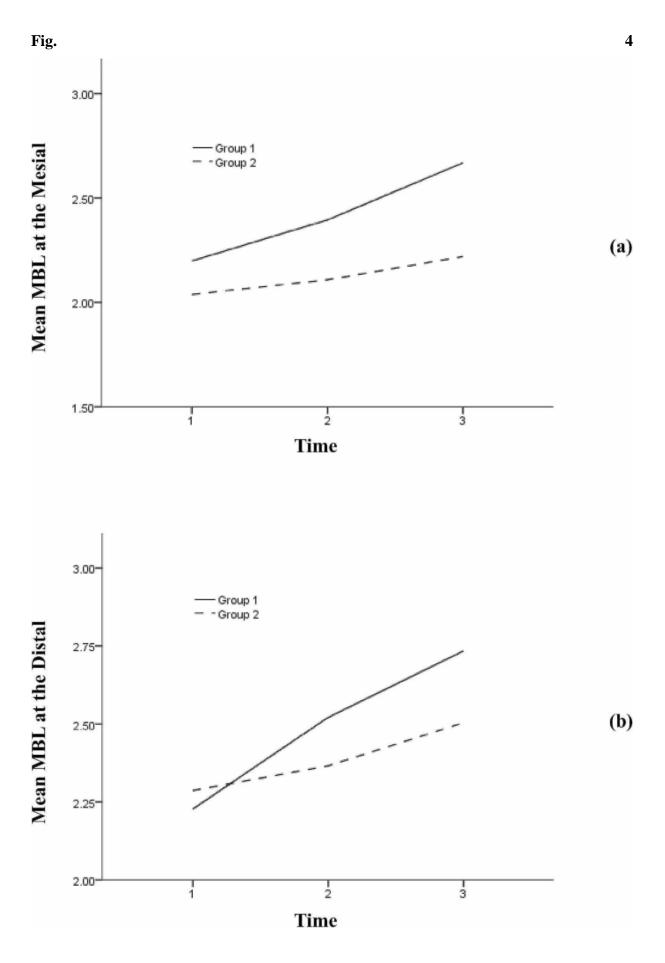

Journal Of Dental College Azamgarh (Official publication of Purvanchal University)

53

The trend of (a) Mesial MBL and (b) Distal MBL during the study period based on each group

MBL Response	Group	Comparison	MD (95% CI)	P-value
Mesial	1 a		-0.1960 (-	< 0.001
			0.2780, -0.1140)	
		b	-0.4695 (-	< 0.001
			0.5698, -0.3692)	
		с	-0.2735 (-	< 0.001
			0.3597, -0.1873)	
	2	a	-0.0700 (-	0.026
			0.1317, -0.0083)	
		b	-0.1817 (-	< 0.001
			0.2746, -0.0888)	
		с	-0.1117 (-	< 0.001
			0.1718, -0.0515)	
Distal	1	a	-0.2940 (-	< 0.001
			0.4335, -0.1545)	
		b	-0.5070 (-	< 0.001
			0.6529, -0.3611)	
		c	-0.2130 (-	< 0.001
			0.2718, -0.1542)	
	2	a	-0.0789 (-	< 0.001
			0.1100, -0.0478)	
		b	-0.2172 (-	< 0.001
			0.2895, -0.1449)	
		с	-0.1383 (-	< 0.001
			0.1889, -0.0877)	

Table 3 Within-group comparison of MBL responses based on each group

MD: Mean difference a: Time 1 – Time 2 b: Time 1 – Time 3 c: Time 2 – Time 3

Changes in GR and the frequency of positive BoP

In the FDBA group, 0 mm and 1 mm GR were observed in 18 (45%) and 11 (55%) subjects at six months post-delivery. These values were 16 (89%) and 2 (11%) for the PRF group. After 12 months, 9 (45%), 8 (40%), and 3 (15%) of subjects in Group 1 showed 0, 1, and 2 mm of gingival recession, respectively. Meanwhile, the

PRF group's results were similar to those at the six-month follow-up. According to the findings of the logistic regression model, the comparison of GR between the study groups was statistically significant at both follow-ups. That is, Group 2 decreased the risk of GR by almost 90% at both followups.

The frequency of positive BoP around implants at six months was observed in four

subjects of Group 1 [mesial: 1 (5.0%); distal: 3 (15%)] and ten subjects of Group 2 [mesial: 5 (27.8%); distal: 5 (27.8%)]. After 12 months, these values were positive in 10 Group 1 subjects [mesial: 4 (20.0%); distal: 6 (30.0%)] and 9 Group 2 subjects [mesial: 4 (22.2%); distal: 5 (27.8%)]. Although Group 2 seemed to have increased the risk of mesial BoP at both follow-ups and the risk of distal BoP at the second follow-up, the Risk Ratios (RRs) were not statistically significant (Table 4). Moreover, Cochran's Q test revealed an increasing trend for both GR and BoP outcomes. However, that was not significant for GR in Group 2 (Table 5).

# Table 4 Risk of GR and BoP in Group 2 compared to Group 1

Outcome	Category	Time	Group 1 (FDBA)	Group 2 (PRF)	RR (95%) CI)	P-value
GR	0	2	9 (36)	16 (64)	0.102 (0.018,	0.009
	1		11 (85)	2 (15)	0.568)	
	0	3	9 (36)	16 (64)	0.113 (0.020,	0.013
	1		10 (83)	2 (17)	0.631)	
BoP (Mesial)	0	2	19 (59)	13 (41)	7.308 (0.763,	0.085
	1		1 (17)	5 (83)	70.028)	
	0	3	16 (53)	14 (47)	1.143 (0.240,	0.867
	1		4 (50)	4 (50)	5.441)	
BoP (Distal)	0	2	17 (57)	13 (43)	2.179 (0.439,	0.341
× /	1		3 (38)	5 (63)	10.830)	
	0	3	14 (52)	13 (48)	0.897 (0.220,	0.880
	1		6 (55)	5 (45)	3.663)	

Values were presented as number (percent), RR: Risk ratio, CI: Confidence interval

Outcome	Group	Comparison
GR	1	P12 < 0.001
		P13 < 0.001
	2	NS
BoP (Mesial)	1	P13 = 0.043
	2	P12=0.019
BoP (Distal)	1	P13 = 0.008
	2	P12=0.043
		P13 = 0.043

Table 5 Within-group comparison of GR and BoP

NS: Not Significant; P12: Comparison of time 1 and time 2; P13: Comparison of time 1 and time 3

# **DISCUSSION:**

The principles of guided bone regeneration, minimally invasive tooth extraction. protection of the initial blood coagulum, and introduction of biomaterials within the extraction socket are all part of the ARP protocol <sup>40</sup>, aimed at preserving the alveolar bone's initial volume and structural integrity to achieve an aesthetically pleasing and functionally sound prosthetic reconstruction following implant therapy <sup>41</sup>. PRF, a complex natural scaffold derived from centrifuged blood and purely autologous, is one such scaffold used in soft and hard tissue regeneration <sup>42</sup>. Numerous studies showing osteoblast and gingival fibroblast proliferation and differentiation have demonstrated the applicability of PRF as a biologically active scaffold <sup>26,43,44</sup>. On the other hand, allogenic bone graft

materials, such as mineralized FDBA, are among the most widely used biomaterials in alveolar ridge preservation <sup>16</sup>.

This study compared the hard tissue stability and soft tissue changes around dental implants placed in the preserved extraction sites with FDBA or PRF by comparing MBL, BoP, and gingival recession six and 12 months after loading the implants. At 6 and 12 months, the FDBA and PRF groups' mean MBL at the mesial or distal of implants did not vary significantly from one another. Compared to the FDBA group, the mean gingival recession was considerably lower in the PRF group. The gingival level was stable in 89% of the implants placed in the preserved bone by PRF, while it receded 1–2 mm in 55% of cases in the FDBA group; however, BoP was not significantly different in both groups. Therefore, the null hypothesis was partially rejected.

Galindo- Moreno et al. defined a cut-off value of 0.44 mm MBL six months postloading to ensure a high implant success rate after one year <sup>10</sup>. The initial bone loss after implant loading in the present study as less than 0.29 mm at six months, which might indicate a high long-term success rate in both groups. Similarly, this study showed that FDBA and PRF resulted in high soft and hard tissue stability after loading the implants placed in preserved postextraction sites. At the same time, there was no need for further bone grafting at implant placement, which was in line with other studies <sup>31,45</sup> that justified that the need for further bone grafting at implant placement was reduced using a ridge preservation procedure. To minimize bias in assessing the result of this study, the diameter of the implants was selected so that at least 1 mm of buccal bone was maintained after implant insertion. Hence, the implants were narrow or standard in diameter according to the existing bone.

Whether PRF for bone regeneration is more advantageous than bone grafting alone is still disputed. A systematic review by Castro et al. assessed the efficacy of L-PRF in preserving the alveolar ridge for implant placement. They concluded that applying L-PRF is easy, cost-beneficial, and has optimal biological properties <sup>46</sup>. As supported by several other studies <sup>25,47</sup>, this procedure minimizes morbidity and pain, speeds up wound healing, and new soft/hard tissue regeneration <sup>48,49</sup>—all of which contribute to enhanced long-term implant stability by minimizing marginal and buccal bone loss <sup>26,50,51</sup>. Furthermore, certain systematic reviews have demonstrated encouraging results for PRF's potential to maintain bone volume after ARP interventions, either by itself or combination with other grafting in materials 52,53.

A randomized controlled clinical trial with human histologic samples showed that using L-PRF, produced by the same protocol as this study, in extraction sockets could reduce horizontal and vertical bone loss and enhance new bone formation in histomorphometric analysis after three months <sup>54</sup>. In this study, PRF, without using any additional biomaterial as a space maintainer, yielded comparable results at follow-ups with FDBA. In a similar study by Azangookhiavi et al., after three months PRF following implant insertion, application in extraction sockets produced identical ridge width and height outcomes to FDBA <sup>16</sup>. The current research demonstrated that the height of preserved peri-implant bone following ARP could be maintained one year after implant loading

in these two groups. Clark et al. <sup>35</sup> also examined the effectiveness of A-PRF alone or in combination with FDBA in enhancing alveolar dimensional stability and vital bone formation in ARP. Their results showed no significant differences between study groups regarding alveolar width resorption; compared to the FDBA group, the A-PRF group had a significantly more vital bone. They have credited the concentrated and intrinsic growth factors found in A-PRF for the increased formation of vital bone.

Hehn et al. compared the application of PRF in partial thickness soft tissue flaps around dental implants. They failed to show the advantage of using PRF with the splitflap technique in thickening an initially thin mucosa around implants 55. However, in the present study, flap elevation or splitting, which may result in nutritional deficiencies of the site, was not performed, and the results of PRF indicated minor soft tissue changes and less gingival recession compared to FDBA at six and 12 months. In the present study, gingival recession increased to a small extent over 12 months after restoration delivery only in the FDBA group. In general, our findings revealed the superiority of PRF to FDBA regarding soft tissue health and recession. It can be assumed that using PRF for ARP could help form a higher-quality soft tissue more

resistant to recession. This finding can be of great importance for using PRF in the esthetic zone where gingival recession can jeopardize the success rate of the treatment. PRF membranes are determined to be a predictable choice in treating gingival recessions and are even regarded as an alternative to gingival grafts due to their regenerative potential <sup>56</sup>.

To avoid group heterogeneity, only simple sockets without any buccal bone defect were selected in the present study. Furthermore, the teeth with a lack of keratinized gingiva were excluded since one of the essential factors influencing the marginal bone loss and gingival recession after implant loading is the vertical mucosal thickness; a thin mucosa ( $\leq 2$  mm) can be significantly associated more with <sup>57</sup>. Furthermore, complications other studies have also used the resorbable collagen sponge similarly utilized in this study to stabilize the socket wound in the FDBA group <sup>35,36</sup>. Any gain in new bone formation from utilizing this dressing could be ascribed to the graft material itself <sup>35</sup>. There are also disadvantages to using PRF: it requires a centrifuge for preparation, and blood should be taken from the patients, which is invasive. Also, PRF should be prepared right after blood collection and applied immediately in the extraction socket.

The present study also had certain limitations; it would be ideal to study only one region within the jaw for ARP and implant placement. The number of teeth in each area was limited in our study. Thus, we could not assess the soft and hard tissue indices separately for different sites, and the samples could not be standardized in this respect. Similar studies with larger sample sizes and histological analysis on obtained samples at implant site preparation are required to obtain more accurate results. Also, the synergistic effect of PRF in combination with other materials should be evaluated in long-term future studies. The other dimensions of the preserved ridge around implants, like the width of crestal bone, the palatal and buccal bone plate thickness, and bone quality, as well as other peri-implant diseases **REFERENCES:** 

indicators, such as post-loading probing depth, should be evaluated in long-term future studies.

# **CONCLUSION:**

Considering all limitations, this study highlighted the comparable efficacy of PRF to FDBA for marginal bone and alveolar preservation following ridge implant loading. There significant was no difference between PRF and FDBA regarding bleeding on probing outcomes; however, PRF outperformed FDBA in minimizing gingival recession; therefore, considering its optimal efficacy, easy preparation, and low cost, it could be a promising substitute material for ridge preservation.

- Avila-Ortiz G, Elangovan S, Kramer KWO, Blanchette D, Dawson DV. Effect of alveolar ridge preservation after tooth extraction: a systematic review and meta-analysis. J Dent Res. 2014;93(10):950–8.
- Pagni G, Pellegrini G, Giannobile WV, Rasperini G. Postextraction alveolar ridge preservation: biological basis and treatments. Int J Dent. 2012;2012:151030.
- Esposito M, Grusovin MG, Felice P, Karatzopoulos G, Worthington HV, Coulthard P. Interventions for replacing missing teeth: horizontal and

vertical bone augmentation techniques for dental implant treatment. Cochrane Database Syst Rev. 2009;2009(4):Cd003607.

- Rinke S, Nordlohne M, Leha A, Renvert S, Schmalz G, Ziebolz D. Risk indicators for mucositis and periimplantitis: results from a practicebased cross-sectional study. J Periodontal Implant Sci. 2020;50(3):183–96.
- Ortiz-Echeverri AM, Gallego-González C, Castaño-Granada MC, Tobón-Arroyave SI. Risk indicators associated with peri-implant diseases:

a retrospective cross-sectional study of Colombian patients with 1 to 18 years of follow-up. J Periodontal Implant Sci. 2023.

- Park JS, Herr Y, Chung JH, Shin SI, Lim HC. Retrospective analysis of keratinized tissue augmentation using a xenogeneic collagen matrix for resolving peri-implant mucositis and peri-implantitis. J Periodontal Implant Sci. 2023;53(2):145–56.
- Mittal Y, Jindal G, Garg S. Bone manipulation procedures in dental implants. Indian J Dent. 2016;7(2):86– 94.
- Oh TJ, Yoon J, Misch CE, Wang HL. The causes of early implant bone loss: myth or science? J Periodontol. 2002;73(3):322–33.
- Monje A, González-Martín O, Ávila-Ortiz G. Impact of peri-implant soft tissue characteristics on health and esthetics. J Esthet Restor Dent. 2023;35(1):183–96.
- Galindo-Moreno P, León-Cano A, Ortega-Oller I, Monje A, FOV, Catena A. Marginal bone loss as success criterion in implant dentistry: beyond 2 mm. Clin Oral Implants Res. 2015;26(4):e28–34.
- Alzahrani AA, Murriky A, Shafik S. Influence of platelet rich fibrin on post-extraction socket healing: a clinical and radiographic study. Saudi Dent J. 2017;29(4):149–55.
- Hämmerle CH, Araújo MG, Simion M. Evidence-based knowledge on the biology and treatment of extraction sockets. Clin Oral Implants Res. 2012;23(Suppl 5):80–2.
- 13. Gheisari R, Mosaddad SA, Adibi S. Posterior mandibular tooth socket preservation with amniotic membrane and allograft bone versus conventional

methods. J Res Med Dent Sci. 2017;5(5):95.

- 14. Corning PJ, Mealey BL. Ridge preservation following tooth extraction using mineralized freezedried bone allograft compared to mineralized solvent-dehydrated bone allograft: a randomized controlled clinical trial. J Periodontol. 2019;90(2):126–33.
- 15. Fee L. Socket preservation. Br Dent J. 2017;222(8):579–82.
- 16. Azangookhiavi H, Ghodsi S, Jalil F, Dadpour Y. Comparison of the efficacy of platelet-rich fibrin and bone allograft for Alveolar Ridge Preservation after tooth extraction: a clinical trial. Front Dent. 2020;17(1):1–6.
- 17. Crawford C, Kainer M, Jernigan D, Banerjee S, Friedman C, Ahmed F, et al. Investigation of postoperative allograft-associated infections in underwent patients who musculoskeletal allograft implantation. Clin Infect Dis. 2005;41(2):195-200.
- Jamjoom A, Cohen RE. Grafts for Ridge Preservation. J Funct Biomater. 2015;6(3):833–48.
- 19. AlGhamdi AS, Shibly O, Ciancio SG. Osseous grafting part I: autografts and allografts for periodontal regeneration–a literature review. J Int Acad Periodontol. 2010;12(2):34–8.
- 20. Roberts TT, Rosenbaum AJ. Bone grafts, bone substitutes and orthobiologics: the bridge between basic science and clinical advancements in fracture healing. Organogenesis. 2012;8(4):114–24.
- 21. Dohan DM, Choukroun J, Diss A, Dohan SL, Dohan AJ, Mouhyi J, et al. Platelet-rich fibrin (PRF): a second-

generation platelet concentrate. Part I: technological concepts and evolution. Oral Surg Oral Med Oral Pathol Oral Radiol Endod. 2006;101(3):e37–44.

- 22. Choukroun J, Diss A, Simonpieri A, Girard MO, Schoeffler C, Dohan SL, et al. Platelet-rich fibrin (PRF): a second-generation platelet concentrate. Part IV: clinical effects on tissue healing. Oral Surg Oral Med Oral Pathol Oral Radiol Endod. 2006;101(3):e56–60.
- 23. Boora P, Rathee M, Bhoria M. Effect of platelet Rich Fibrin (PRF) on periimplant soft tissue and Crestal Bone in one-stage Implant Placement: a Randomized Controlled Trial. J Clin Diagn Res. 2015;9(4):Zc18–21.
- 24. Lee HJ, Choi BH, Jung JH, Zhu SJ, Lee SH, Huh JY, et al. Vertical alveolar ridge augmentation using autogenous bone grafts and plateletenriched fibrin glue with simultaneous implant placement. Oral Surg Oral Med Oral Pathol Oral Radiol Endod. 2008;105(1):27–31.
- 25. Hamzacebi B, Oduncuoglu B, Alaaddinoglu EE. Treatment of periimplant bone defects with Platelet-Rich Fibrin. Int J Periodontics Restor Dent. 2015;35(3):415–22.
- 26. Naeimi Darestani M, Asl Roosta H, Mosaddad SA, Yaghoubee S. The effect of leukocyte- and platelet-rich fibrin on the bone loss and primary stability of implants placed in posterior maxilla: a randomized clinical trial. Int J Implant Dentistry. 2023;9(1):23.
- 27. Vijayalakshmi R, Rajmohan CS, Deepalakshmi D, Sivakami G. Use of platelet rich fibrin in a fenestration defect around an implant. J Indian Soc Periodontol. 2012;16(1):108–12.

- 28. Strauss FJ, Stähli A, Gruber R. The use of platelet-rich fibrin to enhance the outcomes of implant therapy: a systematic review. Clin Oral Implants Res. 2018;29(Suppl Suppl 18):6–19.
- 29. Guan S, Xiao T, Bai J, Ning C, Zhang X, Yang L, et al. Clinical application of platelet-rich fibrin to enhance dental implant stability: a systematic review and meta-analysis. Heliyon. 2023;9(2):e13196.
- 30. Pan J, Xu Q, Hou J, Wu Y, Liu Y, Li R, et al. Effect of platelet-rich fibrin on alveolar ridge preservation: a systematic review. J Am Dent Assoc. 2019;150(9):766–78.
- 31. Temmerman A, Vandessel J, Castro A, Jacobs R, Teughels W, Pinto N, et al. The use of leucocyte and platelet-rich fibrin in socket management and ridge preservation: a split-mouth, randomized, controlled clinical trial. J Clin Periodontol. 2016;43(11):990–9.
- Suttapreyasri S, Leepong N. Influence of platelet-rich fibrin on alveolar ridge preservation. J Craniofac Surg. 2013;24(4):1088–94.
- 33. Iasella JM, Greenwell H, Miller RL, Hill M, Drisko C, Bohra AA, et al. Ridge preservation with freeze-dried bone allograft and a collagen membrane compared to extraction alone for implant site development: a clinical and histologic study in humans. J Periodontol. 2003;74(7):990–9.
- 34. Koutouzis T, Lundgren T. Crestal bone-level changes around implants placed in post-extraction sockets augmented with demineralized freezedried bone allograft: a retrospective radiographic study. J Periodontol. 2010;81(10):1441–8.

- 35. Clark D, Rajendran Y, Paydar S, Ho S, Cox D, Ryder M, et al. Advanced platelet-rich fibrin and freeze-dried bone allograft for ridge preservation: a randomized controlled clinical trial. J Periodontol. 2018;89(4):379–87.
- 36. Natto ZS, Parashis A, Steffensen B, Ganguly R, Finkelman MD, Jeong YN. Efficacy of collagen matrix seal and collagen sponge on ridge preservation in combination with bone allograft: a randomized controlled clinical trial. J Clin Periodontol. 2017;44(6):649–59.
- 37. Fokas G, Vaughn VM, Scarfe WC, Bornstein MM. Accuracy of linear measurements on CBCT images related to presurgical implant treatment planning: a systematic review. Clin Oral Implants Res. 2018;29(Suppl 16):393–415.
- 38. Fu P-S, Tseng F-C, Lan T-H, Lai P-L, Chen C-H, Chen J-H, et al. Immediate implant placement with and without provisionalization: a comparison of a one-year longitudinal study. J Dent Sci. 2023;18(3):1361–7.
- Mallya S, Lam E. White and Pharoah's Oral Radiology: Principles and Interpretation. Elsevier Health Sciences; 2018.
- 40. MacBeth ND, Donos N, Mardas N. Alveolar ridge preservation with guided bone regeneration or socket seal technique. A randomised, singleblind controlled clinical trial. Clin Oral Implants Res. 2022;33(7):681–99.
- 41. Goutam M, Singh HP, Sharma D, Kumar S, Marish P, Sonune SJ. Assessment of Dimensional Changes in Periodontium with Immediate replacement of tooth by socket-shield technique. J Pharm Bioallied Sci. 2022;14(Suppl 1):S217–9.

- 42. Li Q, Pan S, Dangaria SJ, Gopinathan G, Kolokythas A, Chu S, et al. Plateletrich fibrin promotes periodontal regeneration and enhances alveolar bone augmentation. Biomed Res Int. 2013;2013:638043.
- 43. He L, Lin Y, Hu X, Zhang Y, Wu H. A comparative study of platelet-rich fibrin (PRF) and platelet-rich plasma (PRP) on the effect of proliferation and differentiation of rat osteoblasts in vitro. Oral Surg Oral Med Oral Pathol Oral Radiol Endod. 2009;108(5):707– 13.
- 44. Dohan Ehrenfest DM, Diss A, Odin G, Doglioli P, Hippolyte MP, Charrier JB. In vitro effects of Choukroun's PRF (platelet-rich fibrin) on human gingival fibroblasts. dermal prekeratinocytes, preadipocytes, and maxillofacial osteoblasts in primary cultures. Oral Surg Oral Med Oral Pathol Oral Radiol Endod. 2009;108(3):341-52.
- 45. Cardaropoli D, Tamagnone L, Roffredo A, Gaveglio L. Evaluation of Dental implants placed in preserved and Nonpreserved Postextraction ridges: a 12-Month Postloading Study. Int J Periodontics Restor Dent. 2015;35(5):677–85.
- 46. Castro AB, Meschi N, Temmerman A, Pinto N, Lambrechts P, Teughels W, et al. Regenerative potential of leucocyte- and platelet-rich fibrin. Part B: sinus floor elevation, alveolar ridge preservation and implant therapy. A systematic review. J Clin Periodontol. 2017;44(2):225–34.
- 47. Marenzi G, Riccitiello F, Tia M, di Lauro A, Sammartino G. Influence of leukocyte- and platelet-rich fibrin (L-PRF) in the Healing of simple

postextraction sockets: a Split-Mouth Study. Biomed Res Int. 2015;2015:369273.

- 48. Ucer C, Khan RS. Alveolar Ridge preservation with autologous plateletrich fibrin (PRF): Case reports and the Rationale. Dent J (Basel). 2023;11(10).
- 49. Canellas J, Medeiros PJD, Figueredo C, Fischer RG, Ritto FG. Platelet-rich fibrin in oral surgical procedures: a systematic review and meta-analysis. Int J Oral Maxillofac Surg. 2019;48(3):395–414.
- 50. Guan S, Yang L, Bai J, Ning C, Zhang X, Xiao T, et al. Clinical application of platelet-rich fibrin to enhance dental implant stability: a systematic review and meta-analysis. Research Square; 2022.
- 51. Öncü E, Alaaddinoğlu EE. The effect of platelet-rich fibrin on implant stability. Int J Oral Maxillofac Implants. 2015;30(3):578–82.
- 52. Annunziata M, Guida L, Nastri L, Piccirillo A, Sommese L, Napoli C. The role of autologous platelet concentrates in alveolar socket preservation: a systematic review. Transfus Med Hemother. 2018;45(3):195–203.
- 53. Alrayyes Y, Al-Jasser R. Regenerative potential of platelet Rich Fibrin (PRF) in Socket Preservation in comparison with Conventional Treatment modalities: a systematic review and Meta-analysis. Tissue Eng Regen Med. 2022;19(3):463–75.
- 54. Canellas J, da Costa RC, Breves RC, de Oliveira GP, Figueredo C, Fischer RG, et al. Tomographic and histomorphometric evaluation of socket healing after tooth extraction using leukocyte- and platelet-rich

fibrin: a randomized, single-blind, controlled clinical trial. J Craniomaxillofac Surg. 2020;48(1):24–32.

- 55. Hehn J, Schwenk T, Striegel M, Schlee M. The effect of PRF (platelet-rich fibrin) inserted with a split-flap technique on soft tissue thickening and initial marginal bone loss around implants: results of a randomized, controlled clinical trial. Int J Implant Dentistry. 2016;2(1):13.
- 56. Rodas MARPB, Pazmiño VFC, Lot Vieira FFDS, Junior JFS, Silveira EMV. Platelet-Rich Fibrin in Coverage of Gingival recession: a systematic review and Meta-analysis. Eur J Dent. Mar; 2020;14(2):315–26.
- 57. Lombardi TBF, Salgarello S, et al. Factors influencing early marginal bone loss around Dental implants Positioned Subcrestally: a multicenter prospective clinical study. J Clin Med. 2019;8(8):1168.